Valve ASSIST 2 and VIVIDTM E95 Utilizing advanced imaging to Plan, Guide, and Asses Left Atrium Appendage Closure procedures.

Dr. Garot and Dr. Cormier Institut Cardiovasculaire Paris Sud, Massy (France)

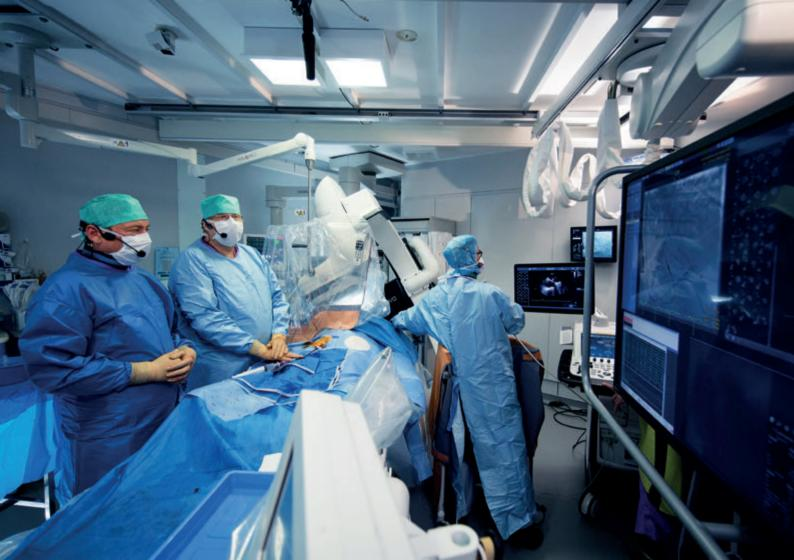

ACHIEVE CLINICAL EXCELLENCE IN LAAC

Greater precision and dose efficiency

POWER UP YOUR CLINICAL CAPABALITIES AND SERVICE LINE POWER UP PRODUCTIVITY

POWER UP PATIENT CARE



ASSIST enables you collect more clinical information, helping you precisely plan, guide, and assess even the most complex interventional procedures.



The portfolio of ASSIST clinical packages provide intuitive planning tools, designed to make your procedures easier, safer, and more efficient.

+-	

By optimizing for minimal dose exposure and maximum IQ quality, your patients will benefit from exceptional diagnostic accuracy and therapeutic efficacy.

The interventional field is growing with ever-expanding capabilities and is migrating to less invasive, safer, and more cost-efficient procedures. With the new generation of GE's advanced interventional imaging solution, ASSIST^{*}, you can expand your clinical versatility and successfully plan, guide, and assess increasingly sophisticated procedures with greater precision and dose efficiency.

Introduction

Dr. Philippe Garot Interventional Cardiologist, Head of Institut Cardiovasculaire Paris Sud (ICPS), Massy - France

VALVE ASSIST 2** FOR INTERVENTIONAL CARDIOLOGISTS

Plan

Segment the 3D CT images of the left atrium to precisely plan the intervention, including:

- Morphology
- Ideal landing zone
- Optimal device size

Guide

Significantly reduce procedure time with the help of CT/X-Ray image fusion, while decreasing contrast media & X-ray dose. Use Valve ASSIST 2 to guide each step with confidence, from the trans-septal puncture to the device deployment ¹.

Assess

Once the device is deployed, employ echocardiography to confirm the device location and evaluate compression before releasing the device.

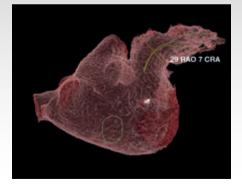

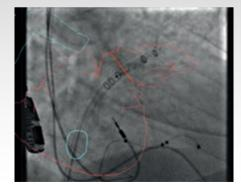

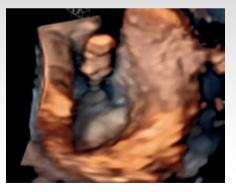

Introduction

Dr. Bertrand CORMIER Echocardiographer at the Institut Cardiovasculaire Paris Sud (ICPS), Massy - France

VIVID E95 FOR ECHOCARDIOGRAPHER

Biplane Views from 4D Dataset with Live FlexiSlice

Reconstruct 2D planes from the 4D-volume dataset in real time, accessing biplane views that can not be achieved by manipulating the TOE probe.

Better 4D-Orientation with HDlive™

Display virtual light and shadow effects inside the body for better 4D-orientation, with the help of a highly developed softwarealgorithm.

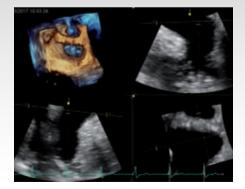

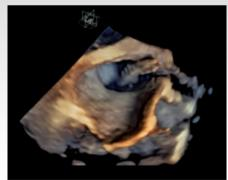

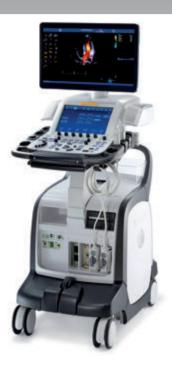

Streamlined Collaboration

Given that soft tissue is not visible by x-ray alone, the LAAC procedure requires simultaneously x-ray and ultrasound imaging to execute each step of the intervention. Clear communication and strong collaboration across medical disciplines are essential to achieve positive clinical outcomes.

Image guidance tools

To facilitate communication within the heart team, CT, X-rays, ultrasound images are visible in real time to both interventional cardiologist and echocardiographer. Thanks to these live images guidance tools, the procedure is smoother and performed quicker¹.

.....

100

ILLUSTRATION WITH A REAL CASE OF LAAC

Typical Clinical Challenges

- LAA and surrounding structures can have a wide variability in their morphology and angulations.
- LAAC procedures require the use of multiple imaging techniques to perform occlusions in a safe and effective way, reduce risks of complications.
- Optimal trajectories, working angulation, trans-septal puncture zone and accurate device delivery location are essential for a positive patient outcome.

Benefits of the solution

- Enhanced Planning of 3D CT images to better visualize the anatomy of the LAA, make key measurements and help select the optimal implantation C-Arm angulation.
- Optimal trajectories & device optimal landing zone overlaid on X-Ray images help improve navigation throughout key steps of the procedure & deliver the device with increased accuracy.
- CT/X-Ray images fusion facilitates communication with the echocardiographer.

Patient information

- Male, 85 years old.
- Medical history :

PCI LCx –BMS(1999) and LAD-DES(2012). CKD on dialysis (2015>), nephroangiosclerosis. Permanent AF (non-valvular). Rectal bleeding episodes after starting a double antiplatelet therapy.
CHA,DS,-VASc: score 4.

And American



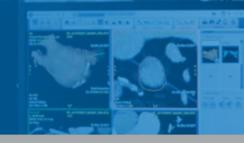

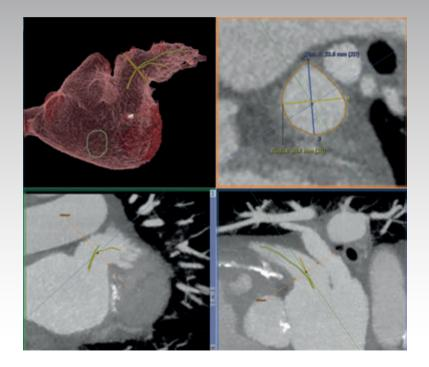

Pre-Procedural Planning Using CT-Scan

The CT volume rendering view allows a strong visualization of the Fossa Ovalis (FO) location (green line, upper-left image).

There are two LAA lobes, the deepest one follows the green line and seems better for the procedure (bottom right image).

CT scanner images also provide information about the ideal working angulation (RAO and CRA), the morphology of the LAA, as well as the location and diameter of the landing zone (orange circle), helping to pre-determine the ideal device size.



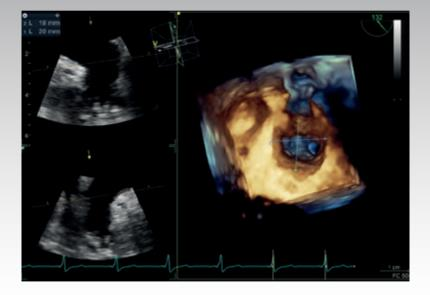

Per Procedure Planning Using Ultrasound

The Live FlexiSlice feature enables biplane views that could otherwise not be achieved by manipulating the TOE probe. This helps reach complex angulation, aligned with the LCx, and helps improve accuracy of the device measurement. It also allows to be in the same angulations than the CT images

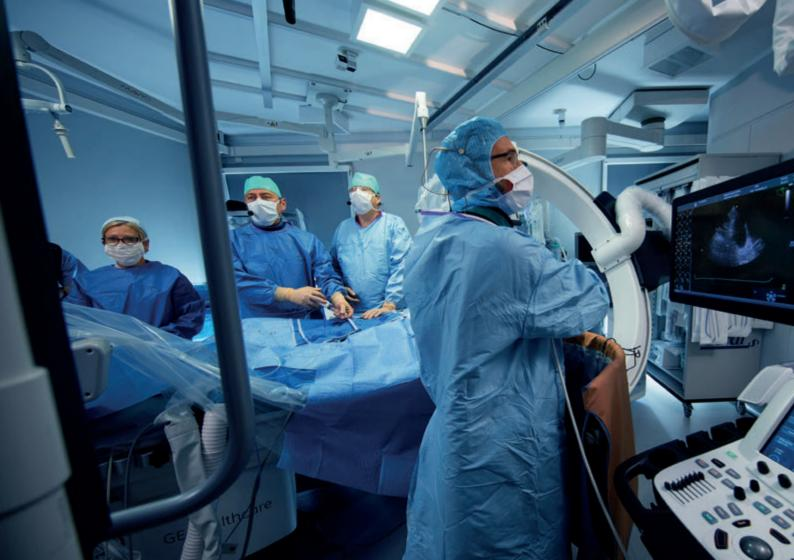



Valve ASSIST 2 and Vivid E95 are complementary to guide each step of the procedure

Trans-Septal Puncture

Guide the Stiff Wire in the LSPV

Introduction of the Pigtail in the LAA Device Deployment

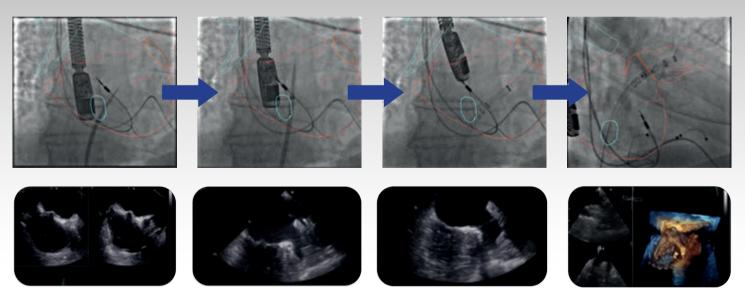

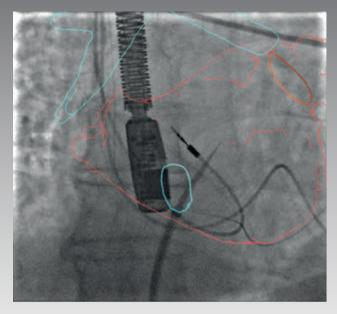

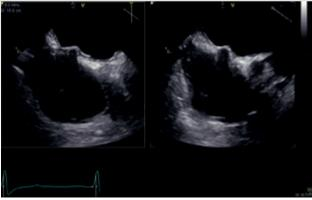

Trans-septal Puncture

With the 3D CT image overlay on the live X-Ray, Valve ASSIST 2 helps the interventional cardiologist visualize the Fossa Ovalis (blue line, upper image), and more effectively guide the sheath to the optimal zone for the trans-septal puncture. The puncture position is then fine-tuned with the help of echocardiography.

This innovative image overlay proved to reduce procedure time, facilitate communication between the echocardiographer and the interventional cardiologist, as well as reduce X-Ray exposure¹.

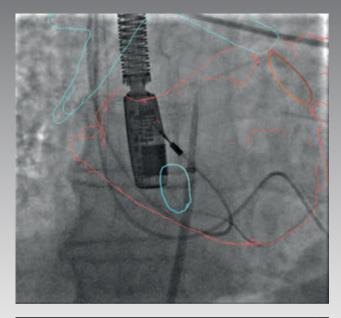

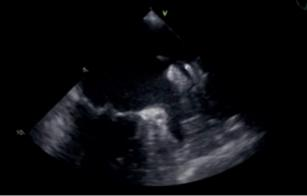

Guide the stiff wire in the LSPV

The 3D CT images are used to overlay the contours of the left atrium onto the Live X-Ray images, helping the interventional cardiologists guide the stiff wire in the PV while avoiding the LAA reducing the risk of perforation and tamponade. Echocardiography is then used to confirm that the stiff wire is well positioned.

Introduction of the pigtail in the LAA

3 CT overlay allows to visualize the contours of the LA and helps the interventional cardiologist position the pigtail with a better accuracy.

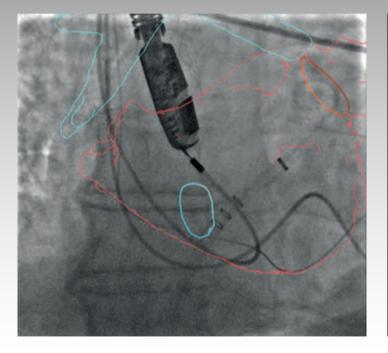

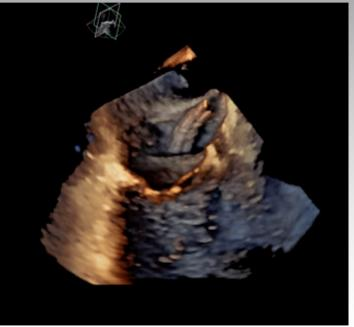

Moving to the working angulation

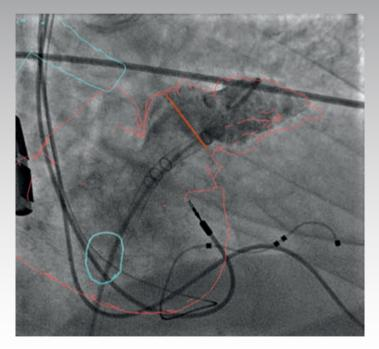

The C arm is moved to the working angulation perpendicular to the landing zone. A quick injection of contrast media helps to precisely align the 3D CT image on angiographic images from table side.

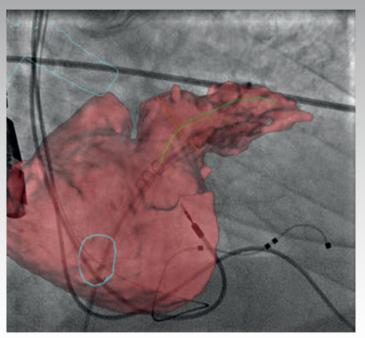

In addition, the volume rendering view is used to better visualize the 3D anatomy with the two projection of the LAA paths defined during CT planning

Deployment of the device

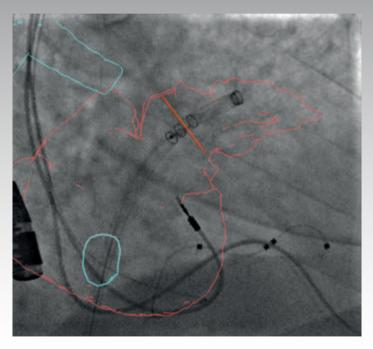

Radiopaque marker bands of the delivery sheath help to adjust its placement/ depth in the LAA regarding to the landing zone easily visible thanks to the overlay.

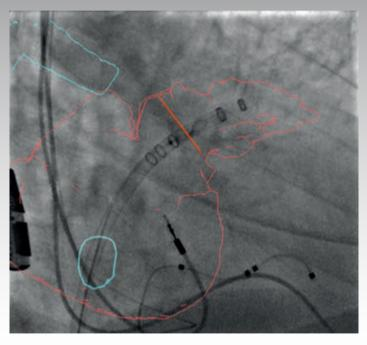

The device is brought to the landing zone. While unsheathing the device, the overlay helps to keep the position of the proximal part of the device stable at the level of the landing zone.

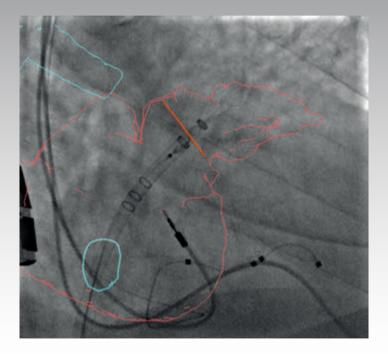

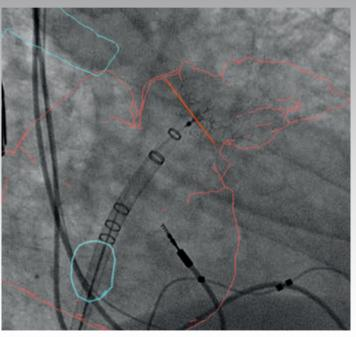

The device is finally deployed and positioned as expected at the level of the landing zone.



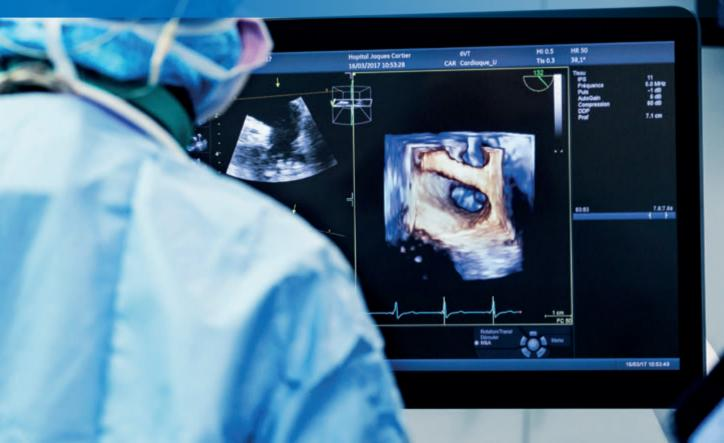

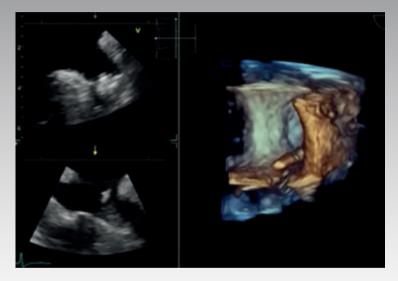

Final assessment

Valve ASSIST 2 allowed to easily guide the procedure and the device deployment. Thus, the position, the anchor, the size and the seal of the device are well confirmed by the echocardiographer utilizing different views.

- The device is stable, checked with the «tug test»
- The device position is distal relative to LAA ostium as planned with CT planning
- The size is measured with its in-situ compression
- There is no residual flow

At the end of the procedure :

Exposure time - Rx time : 0:08:07 - mGy : 230 - Gy.cm2 : 23.28

> ACHIEVE CLINICAL EXCELLENCE IN LEFT ATRIAL APPENDAGE CLOSURE



Challenging Complexity

Transcatheter LAA closure has been associated with potentially serious complications due to the necessity of trans-septal puncture, manipulation of stiff wires and guide catheters in the left atrium and the release of the device in the LAA².



Imaging solutions

Echocardiography guidance is mandatory for LAAC procedures . In performing a trans-septal puncture, a step by step and methodical, patient approach is recommended. For example a properly selected puncture location reduces procedure time and improves the chances of procedural success³.



Limiting Dose

Personnel not previously exposed to ionizing radiation are now frequently close to the X-ray field⁴. Protecting both patients and practitioners from X-Ray dose is critical.

VALVE ASSIST 2 brings new opportunities to improve outcomes in LAAC procedures¹

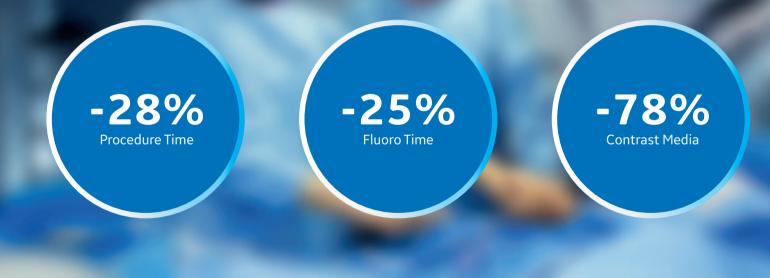

Fusion of 3D CT images together with live X-ray gives additional information to the interventional cardiologist that help reduce the procedure time, fluoro time, and use contrast media. The procedure is faster, with less dose and helps improve confidence through better image guidance. The decrease of the dose is very beneficial for the echocardiographer who plays a key role in the procedure.

A COMPLETE PORTFOLIO, to address your structural heart procedure

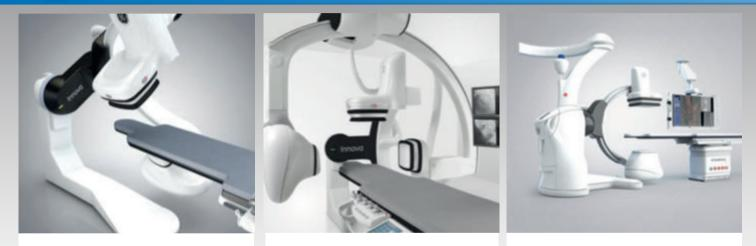

Innova IGS 520 Innova IGS 530

Advanced Visualization Advanced PCI, complex procedures

Innova IGS 620 Innova IGS 630

See the vessels from two different positions with 1 injection in 1 shot

Discovery IGS 730

Rediscover space and movement. Structural heart and Hybrid OR



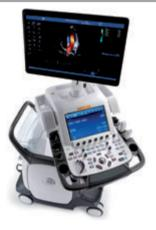



Vivid E95

Premium 4D cardiovascular ultrasound system designed to help you rise above some of today's complex healthcare challenges

Vivid iq

Directly addresses your changing needs with a combination of portability and power that fits right in.

ASSIST, solutions for interventional procedures

EVAR ASSIST 2	Vessel ASSIST	PCI ASSIST
EVAR TEVAR procedures	Complex IR, INR & CTO procedures	IC procedures
Valve ASSIST 2	Needle ASSIST	FlightPlan for Liver (An ASSIST brand)
Structural Heart procedures	Needle guided procedures	IR Liver procedures

BIBLIOGRAPHY

1. Novel Integrated 3D Multi-Detector Computed Tomography and Fluoroscopy Fusion for Left Atrial Appendage Occlusion Procedures . Catheter Cardiovasc Interv 2017;Mar 17, DOI:10.1002/ccd.26998

2. Percutaneous left atrial appendage closure: Technical aspects and prevention of periprocedural complications with the watchman device. World J Cardiol. 2015 Feb 26; 7(2): 65–75.

3. Interventional Procedures for Adult Structural Heart Disease. John Lasala Jason Rogers, Elsevier Saunders, December 2013.

4. Radiation Safety for the Interventional Cardiologist—A Practical Approach to Protecting Ourselves From the Dangers of Ionizing Radiation. Jan 04, 2016 | Gautam Kumar, MD, FACC; Syed Tanveer Rab, MBBS, FACC.

PRIVÉ JACQUES CARTIER

**Valve ASSIST 2 refers to features of Interventional X-ray system: TAVI Analysis and HeartVision 2 *ASSIST solutions are composed of multiple medical devices. For more information, please refer to below web site. www.gehealthcare.com/assist

TM: trademark



GE Healthcare provides transformational medical technologies and services to meet the demand for increased access, enhanced quality and more affordable healthcare around the world. GE (NYSE: GE) works on things that matter - great people and technologies taking on tough challenges. From medical imaging, software & IT, patient monitoring and diagnostics to drug discovery, biopharmaceutical manufacturing technologies and performance improvement solutions, GE Healthcare helps medical professionals deliver great healthcare to their patients.

This presentation was made available by GE Healthcare's guest speaker at the EuroPCR 2017 Congress in Paris, France, during Tools and Techniques session where GE customer is sharing his/her clinical experience with our solutions. The Statements by GE's customers described here are based on results that were achieved in the customer's unique setting. Since there is no "typical " hospital and many variables exist i.e. hospital size, case mix, there can be no guarantee that other customers will achieve the same results.

Data subject to change.

© 2017 General Electric Compagny All rights reserved.

General Electric Compagny reserves the right to make changes in specifications and features shown herein, or discontinue the product described at amy time without notice or obligation. Contact your GE Healthcare representative for the most current information. GE, the GE Monogram, Vivid and HDlive are trademarks of General Electric Compagny. GE Healthcare, a division of General Electric Compagny. GE Medical Systems, Inc., doing business as GE Healthcare.



gehealthcare.com/interventional